# Arterie della circolazione polmonare

→ Terminali



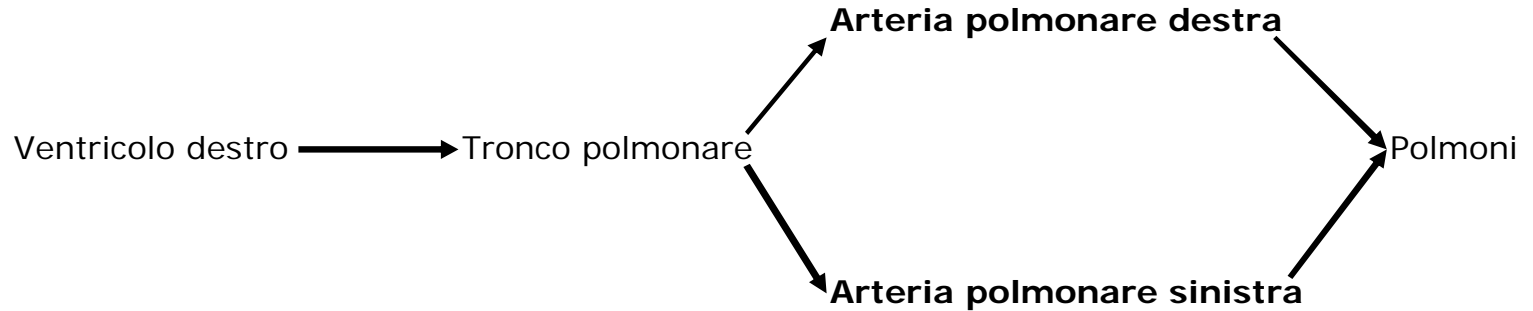

# Arterie della circolazione generale



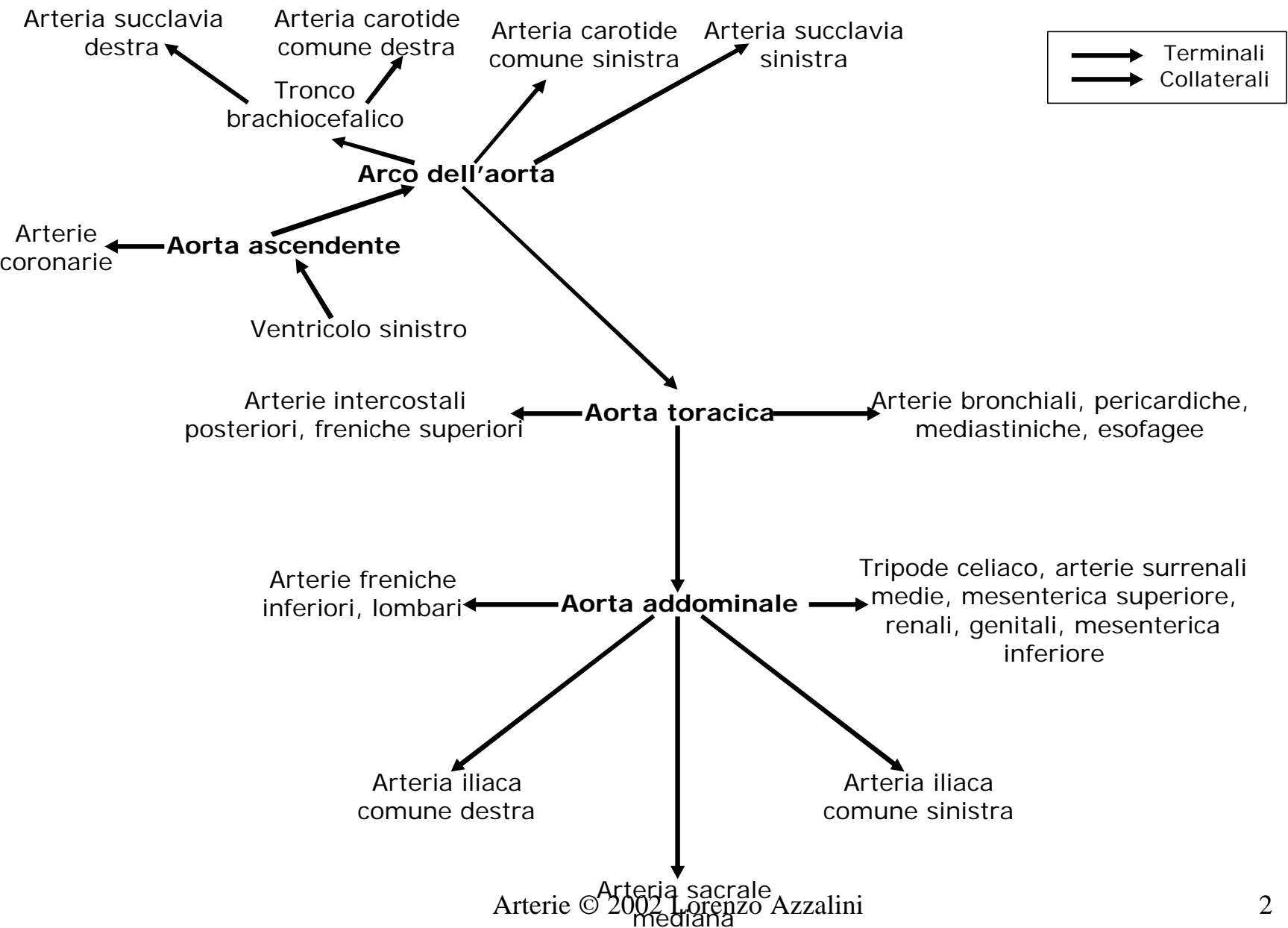

# Arteria carotide comune



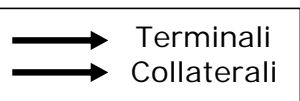

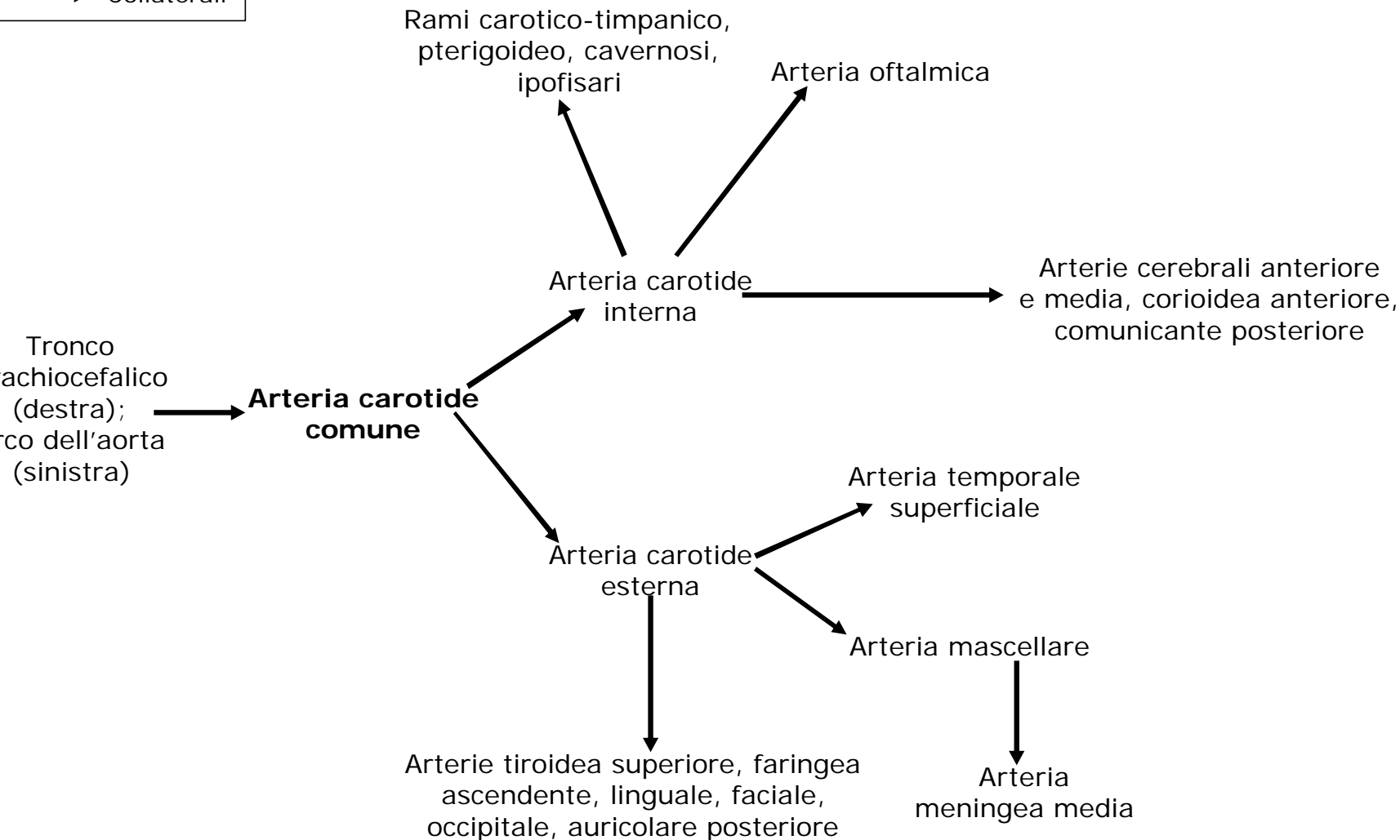

# Arteria succlavia



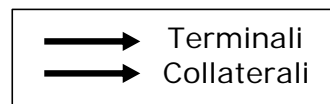

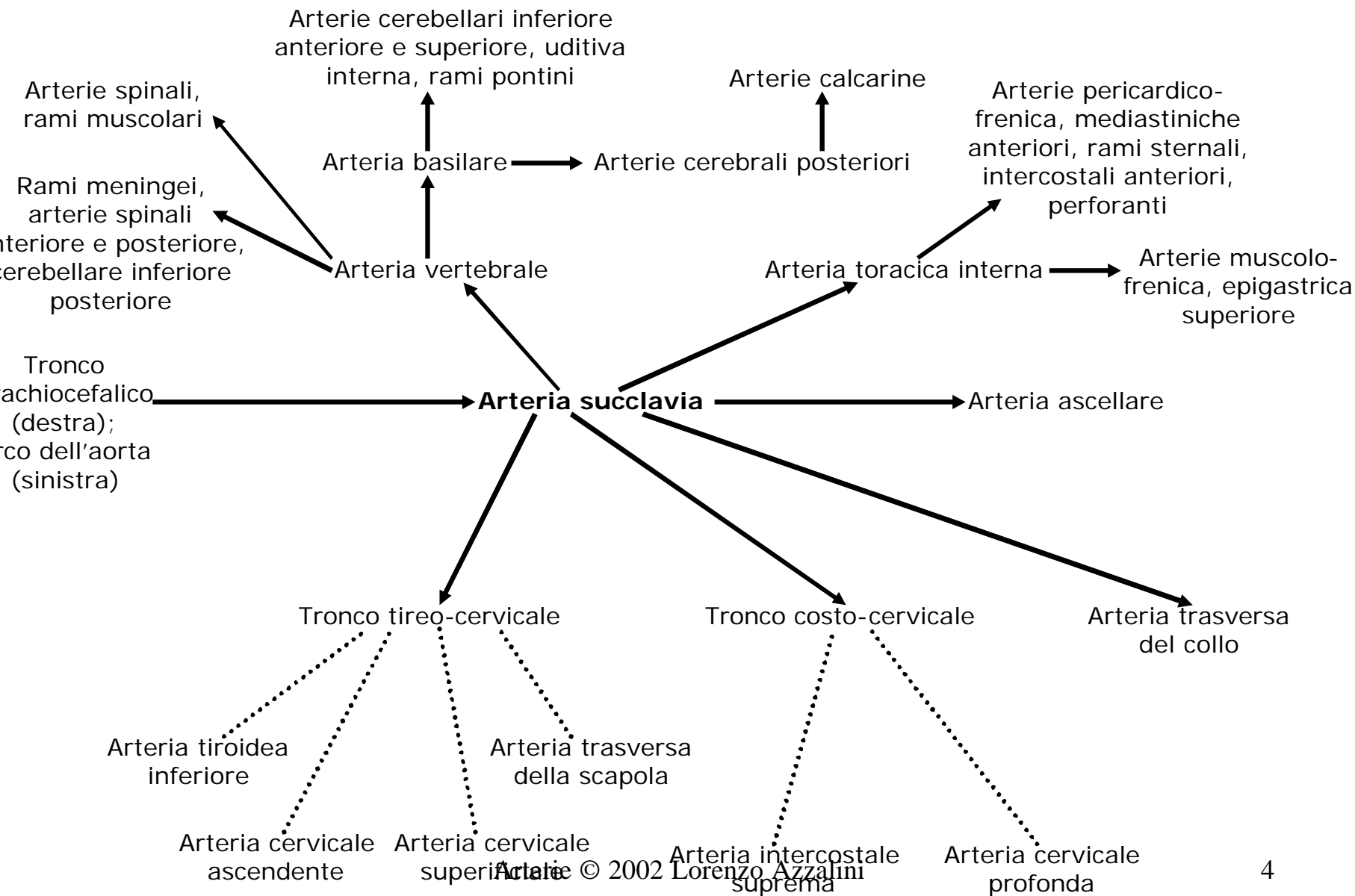

# Arteria ascellare



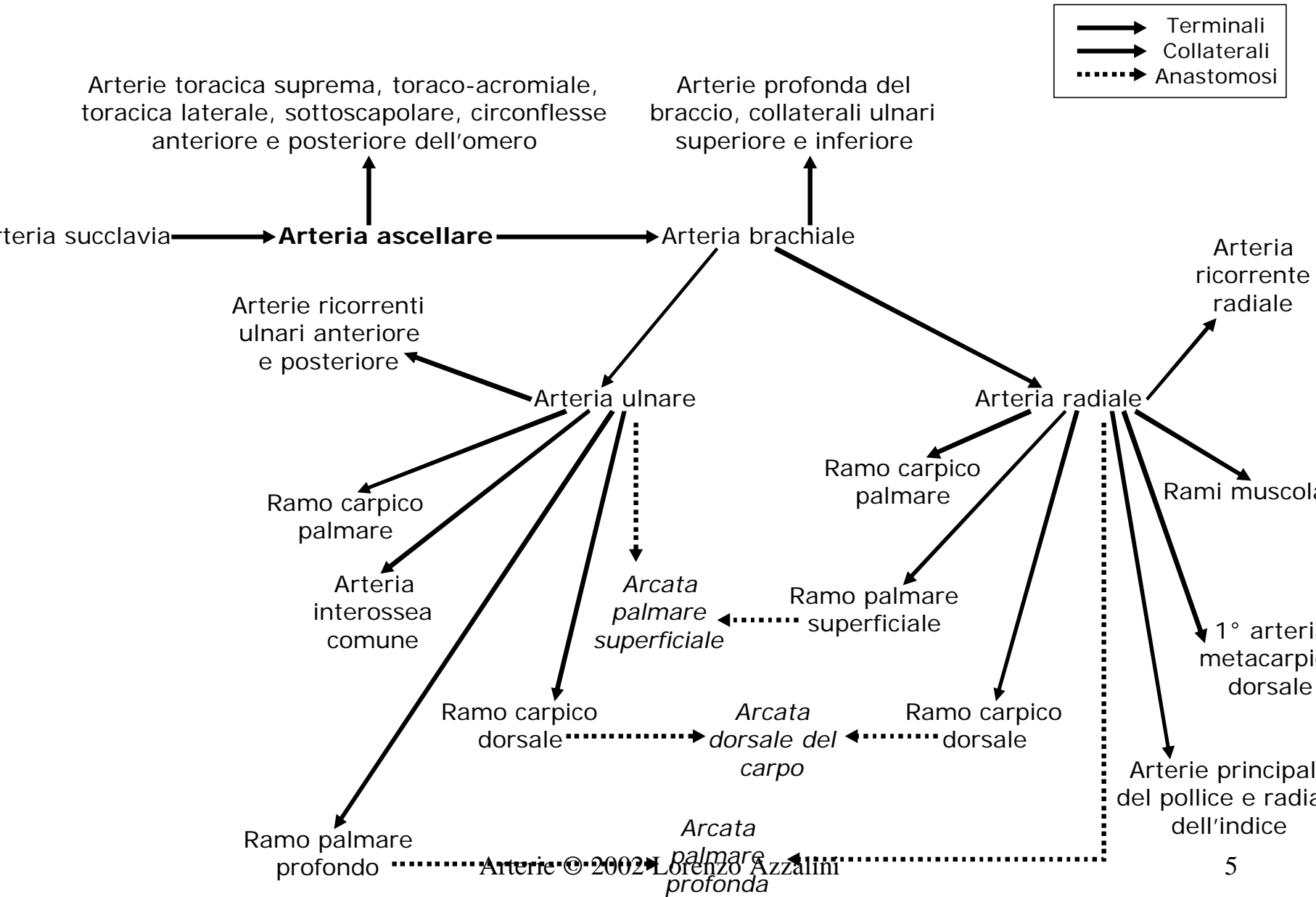

# Circolo di Willis

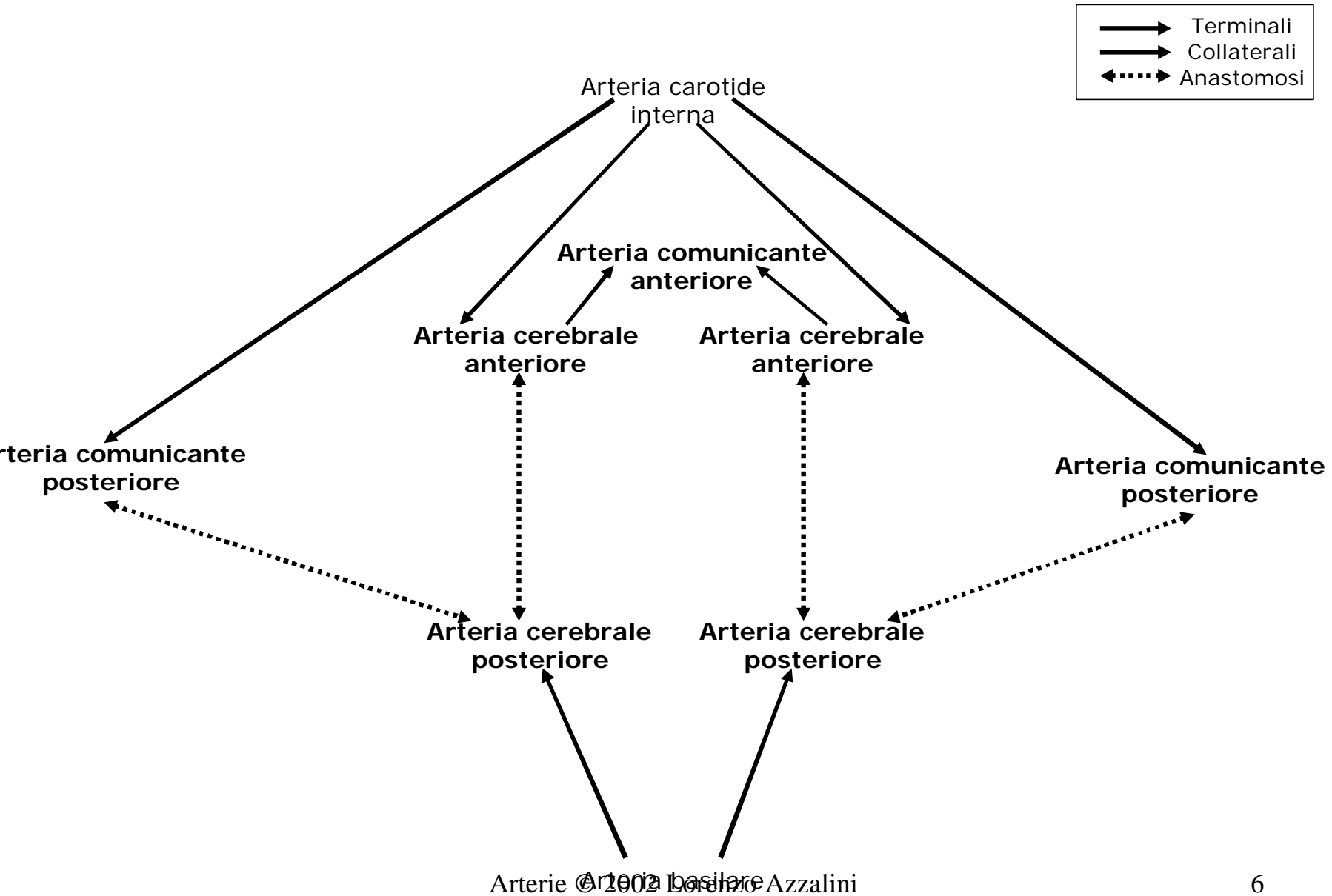

# Aorta ascendente



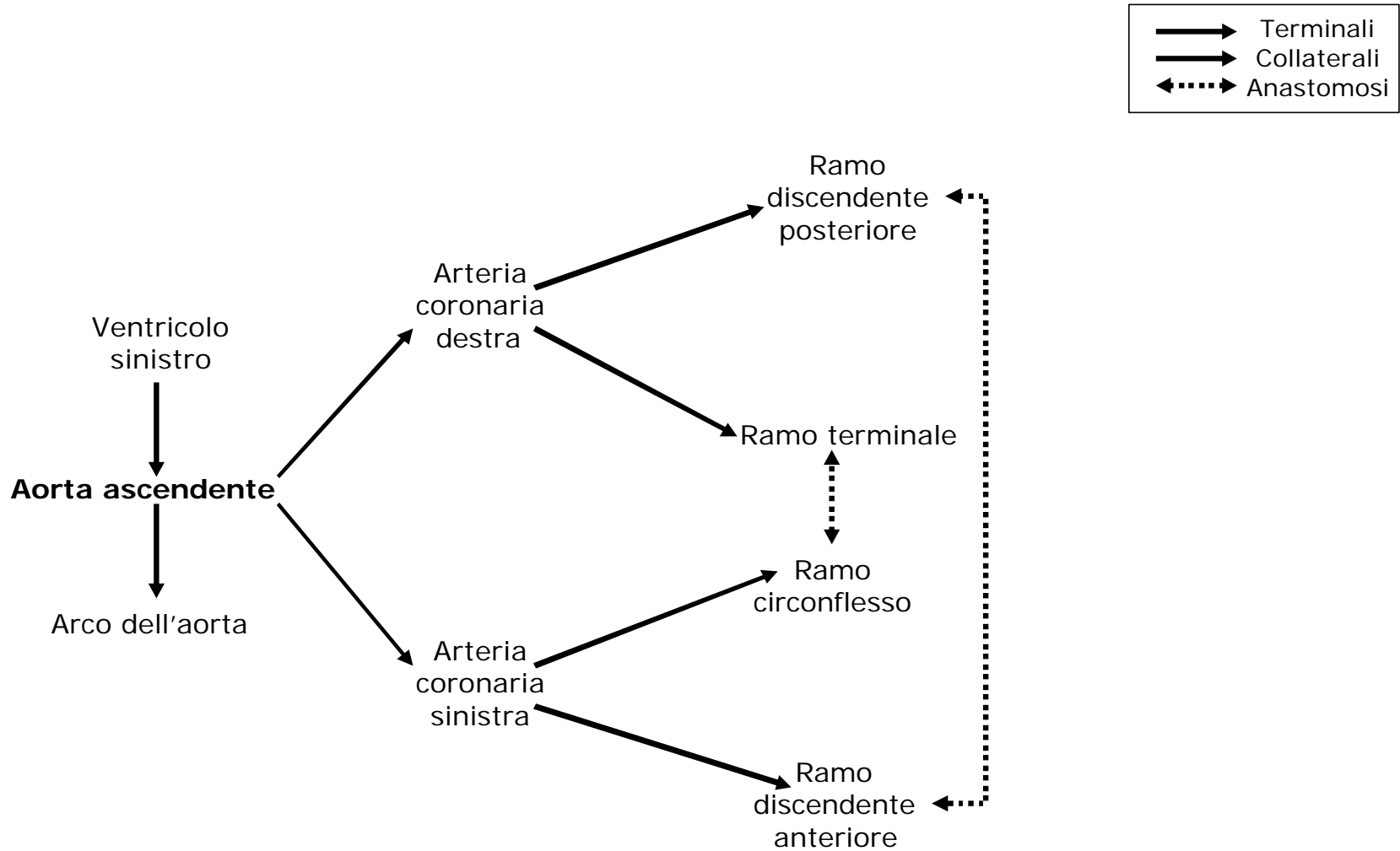

# Aorta toracica

→ Terminali  
→ Collaterali





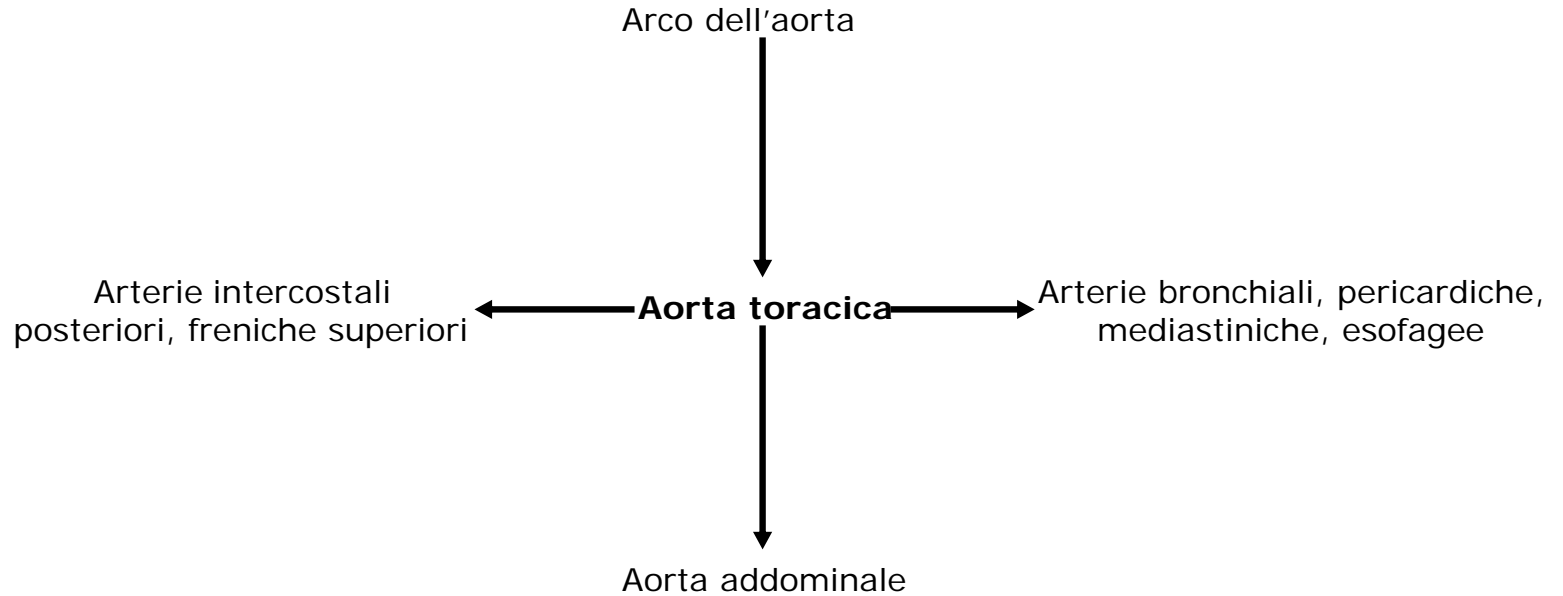

## Aorta addominale



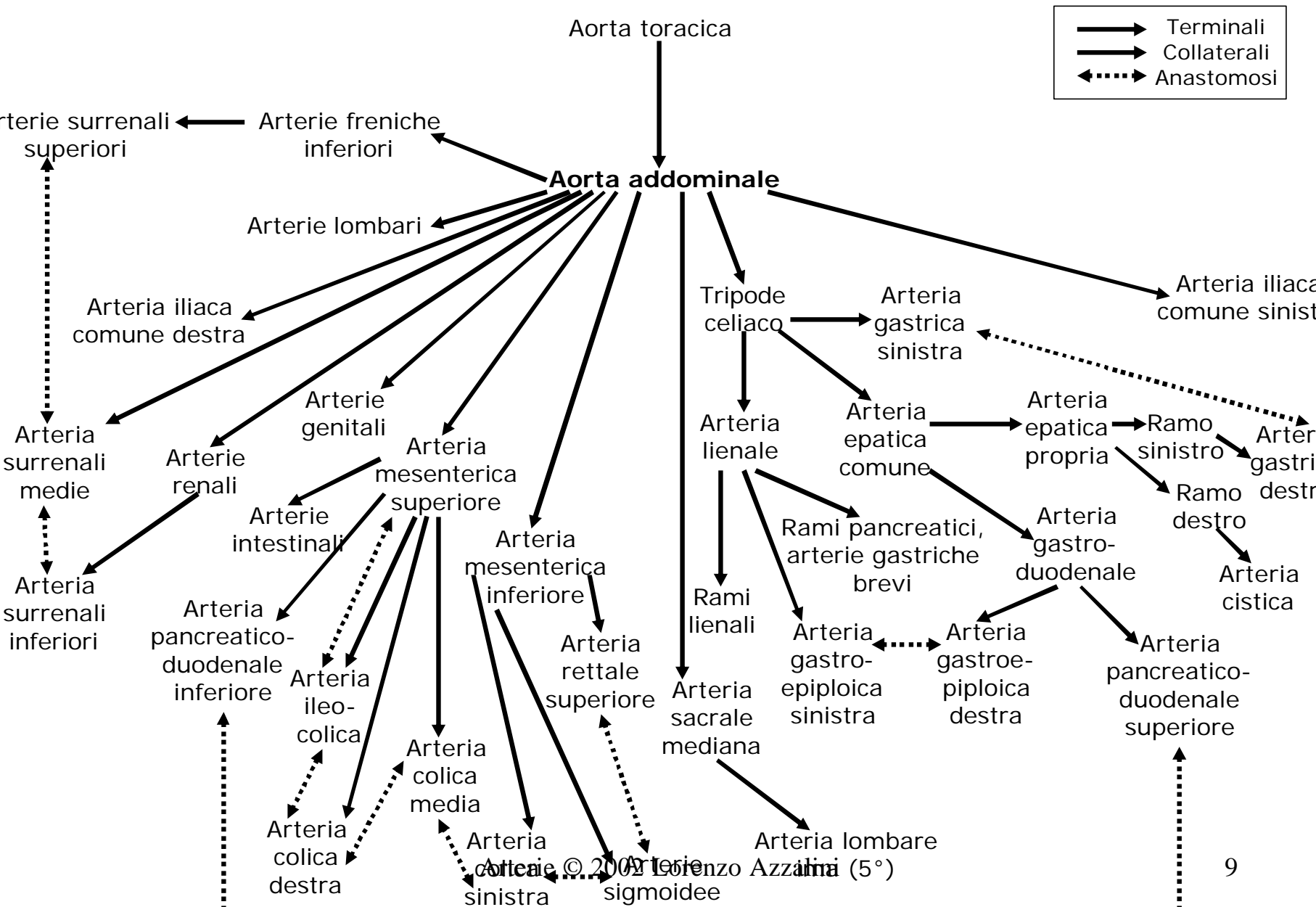

# Arteria iliaca comune

